

Virtual Sheep Brain Dissection

Dura Mater

Superior View

Longitudinal Fissure

Cerebrum

Cerebellum



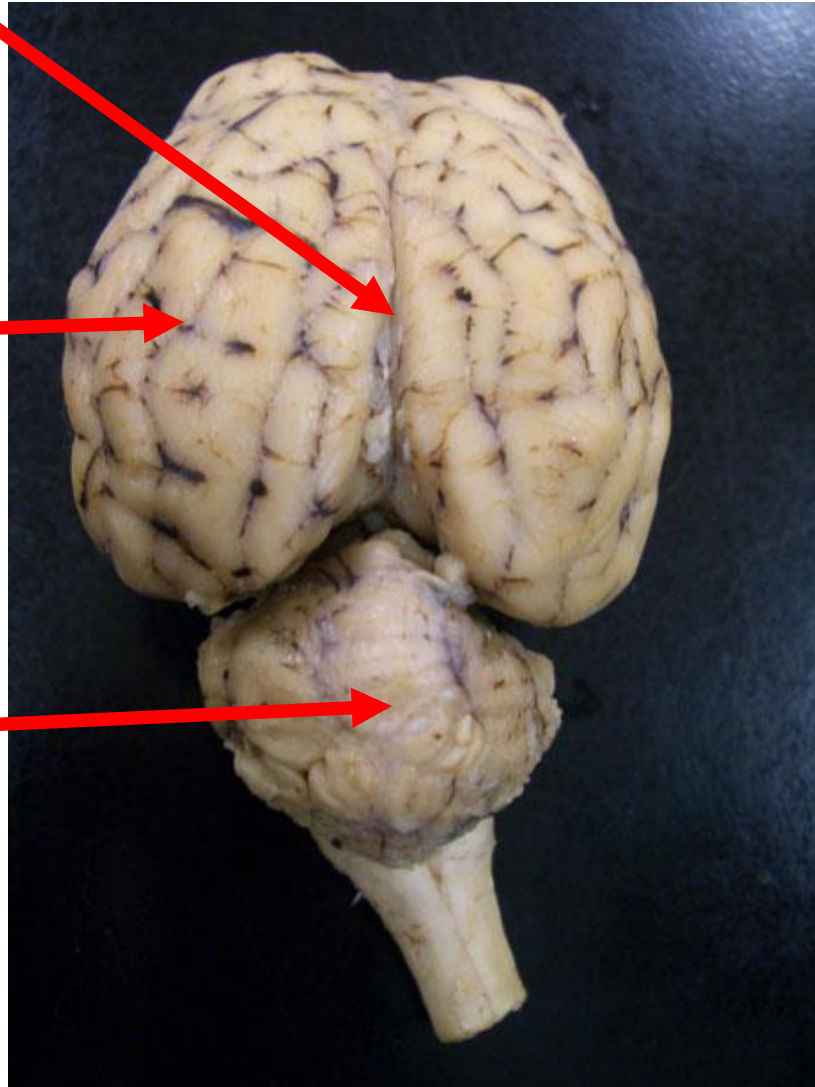

Superior View



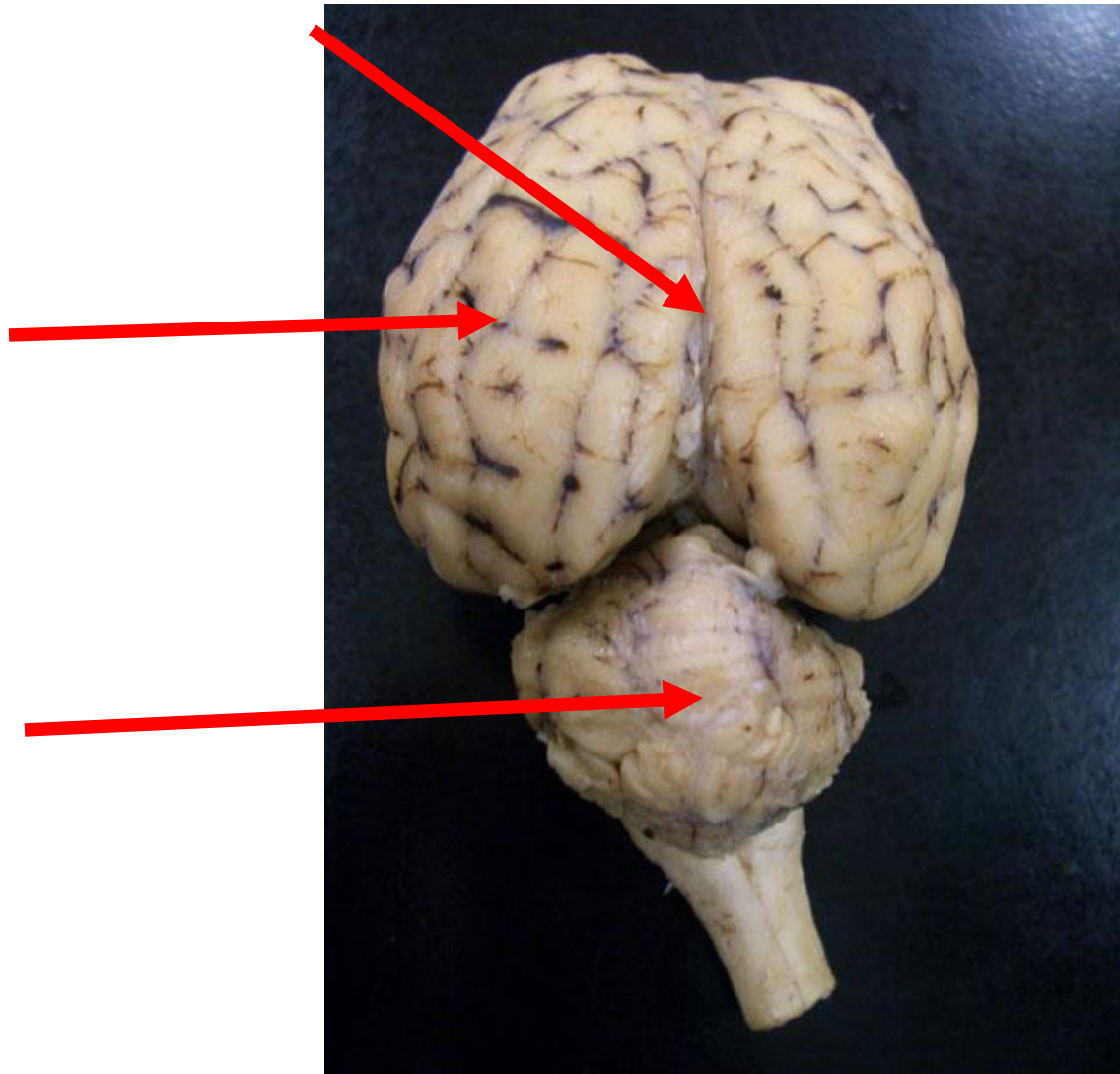

Inferior View

Olfactory Bulbs

Olfactory Tract



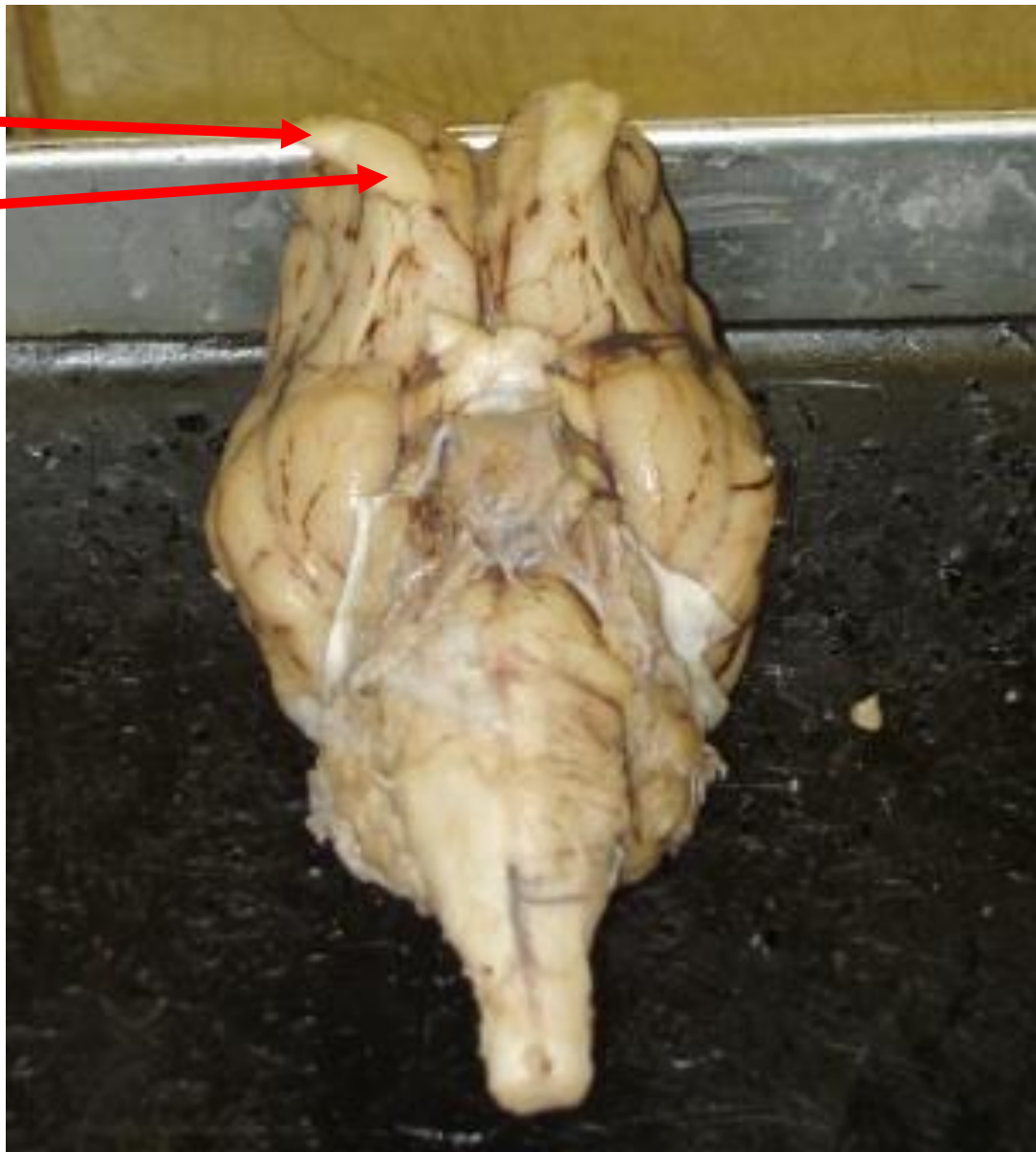

Inferior View

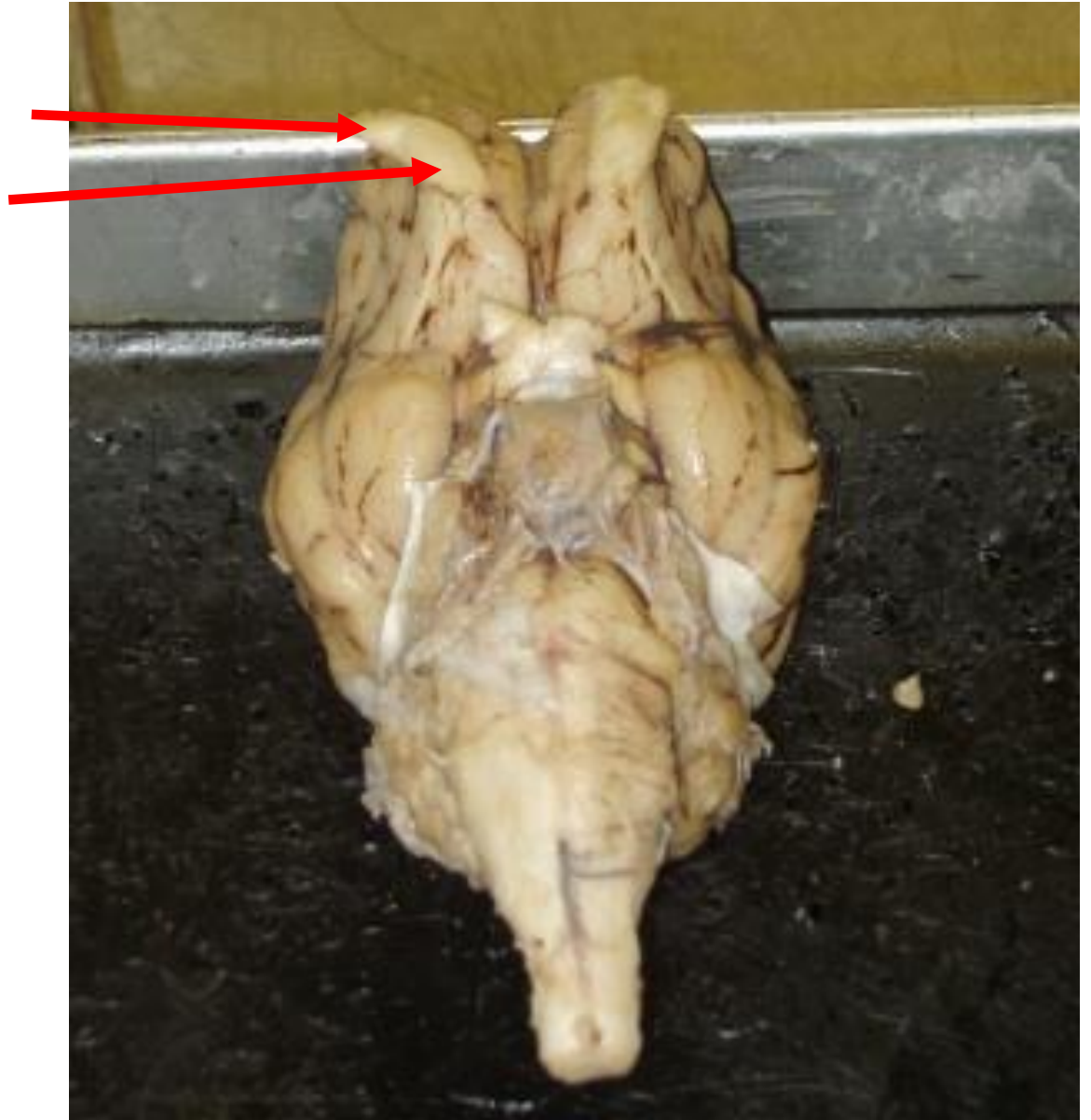

Inferior View:

Optic Nerve

Optic Chiasm

Mammillary Body



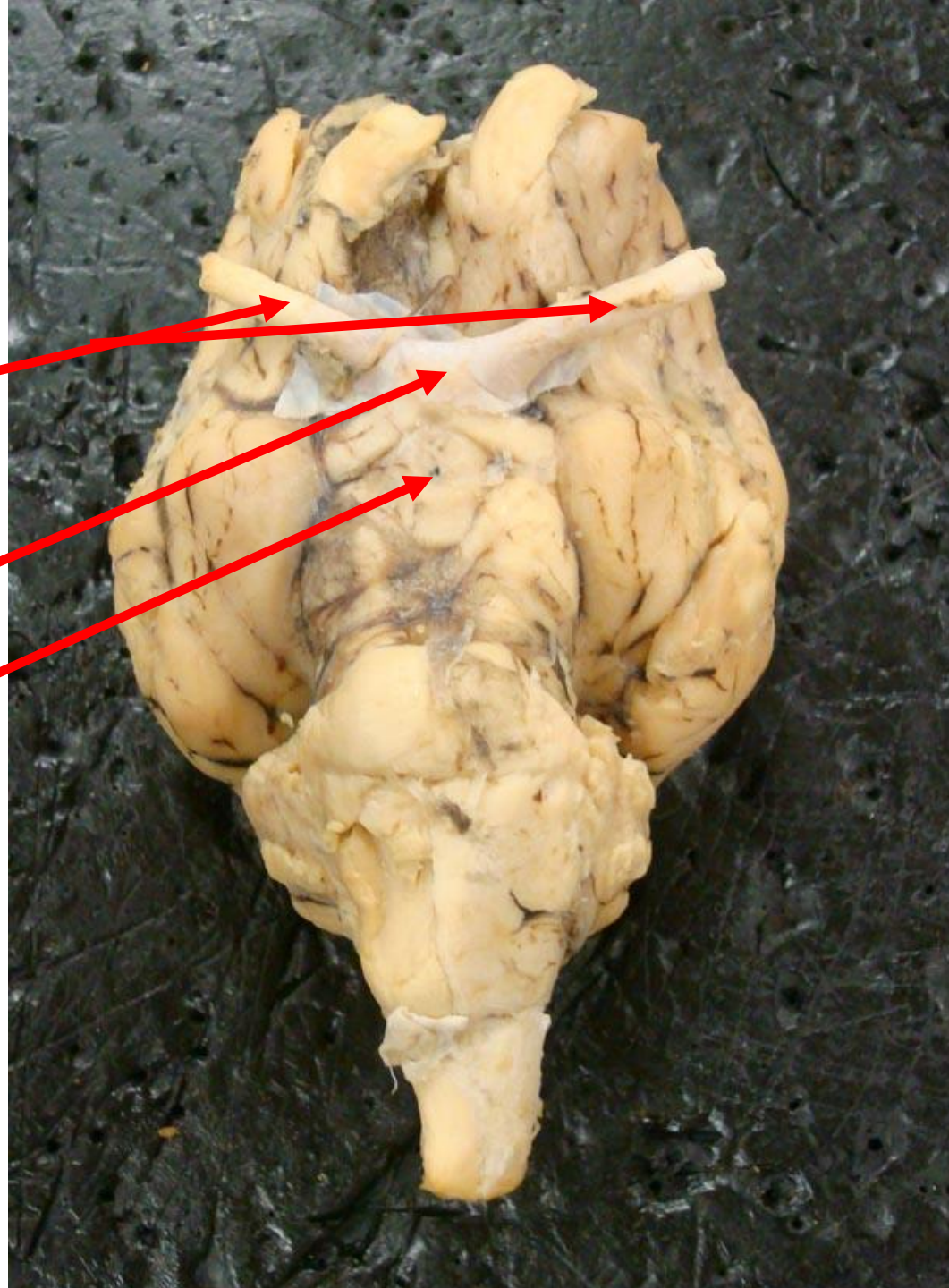

Inferior View:



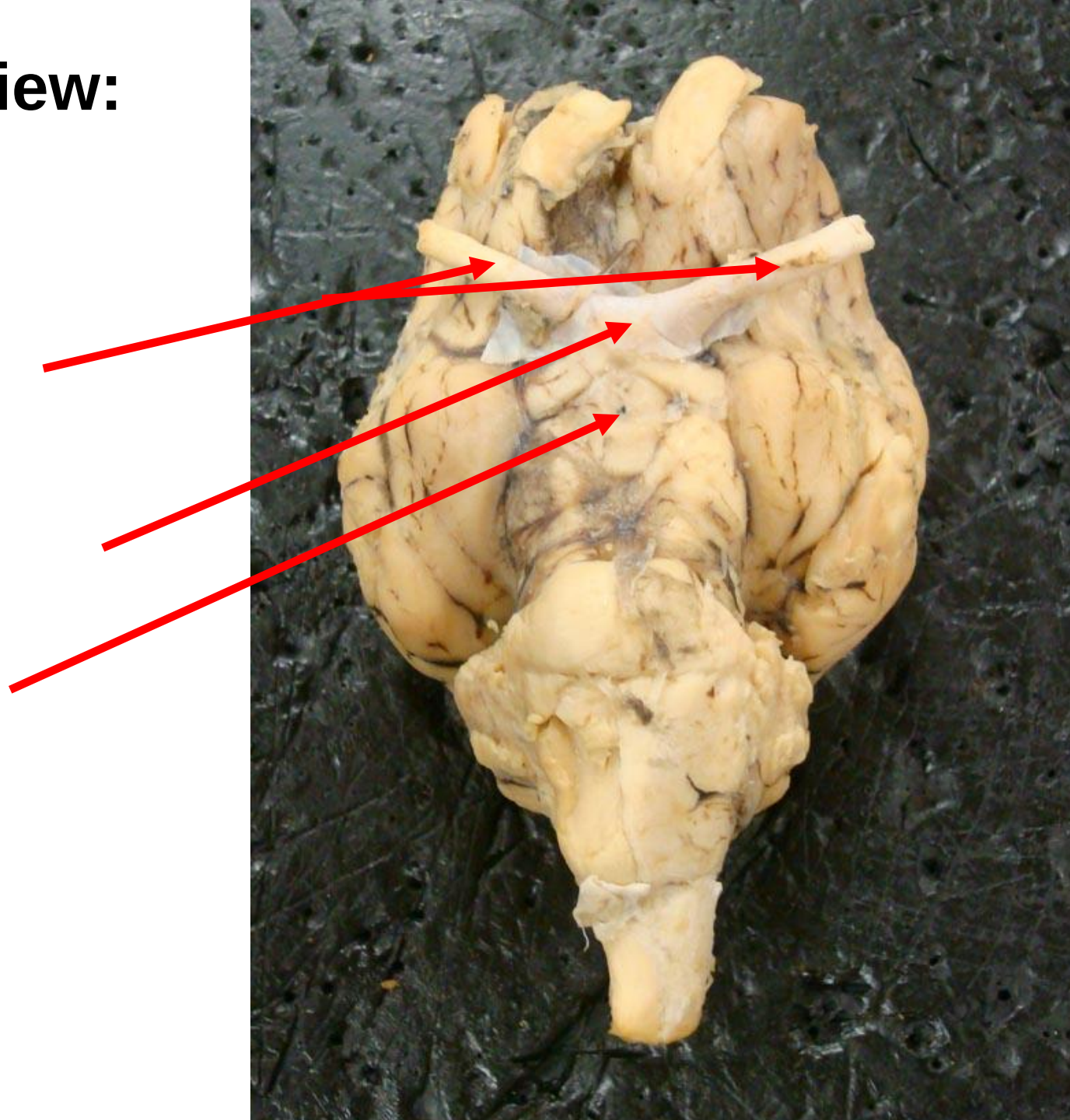

Corpora Quadrigemina

**Corpora
Quadrigemina –
Superior Colliculi**

**Corpora
Quadrigemina –
Inferior Colliculi**



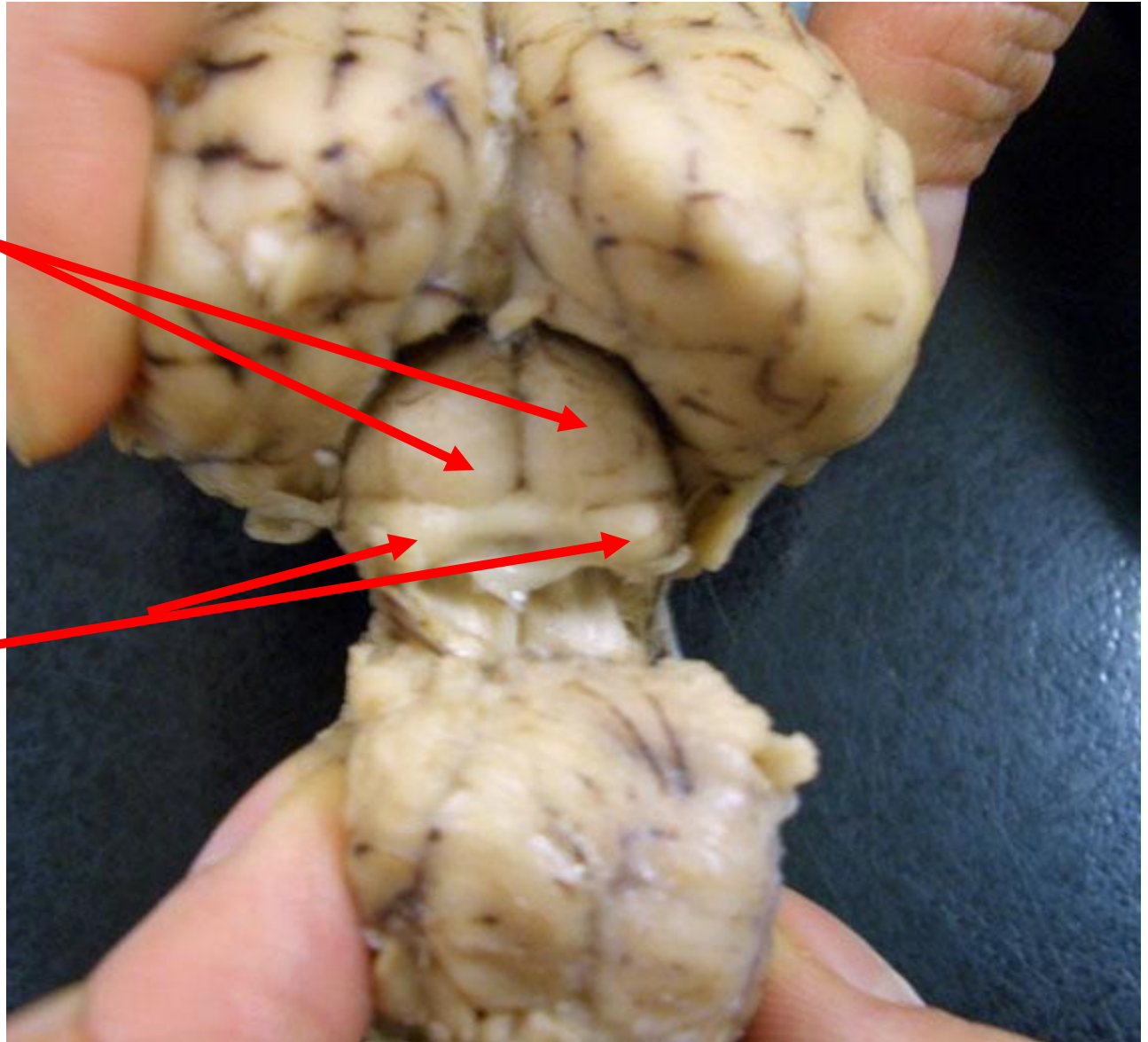

Corpora Quadrigemina



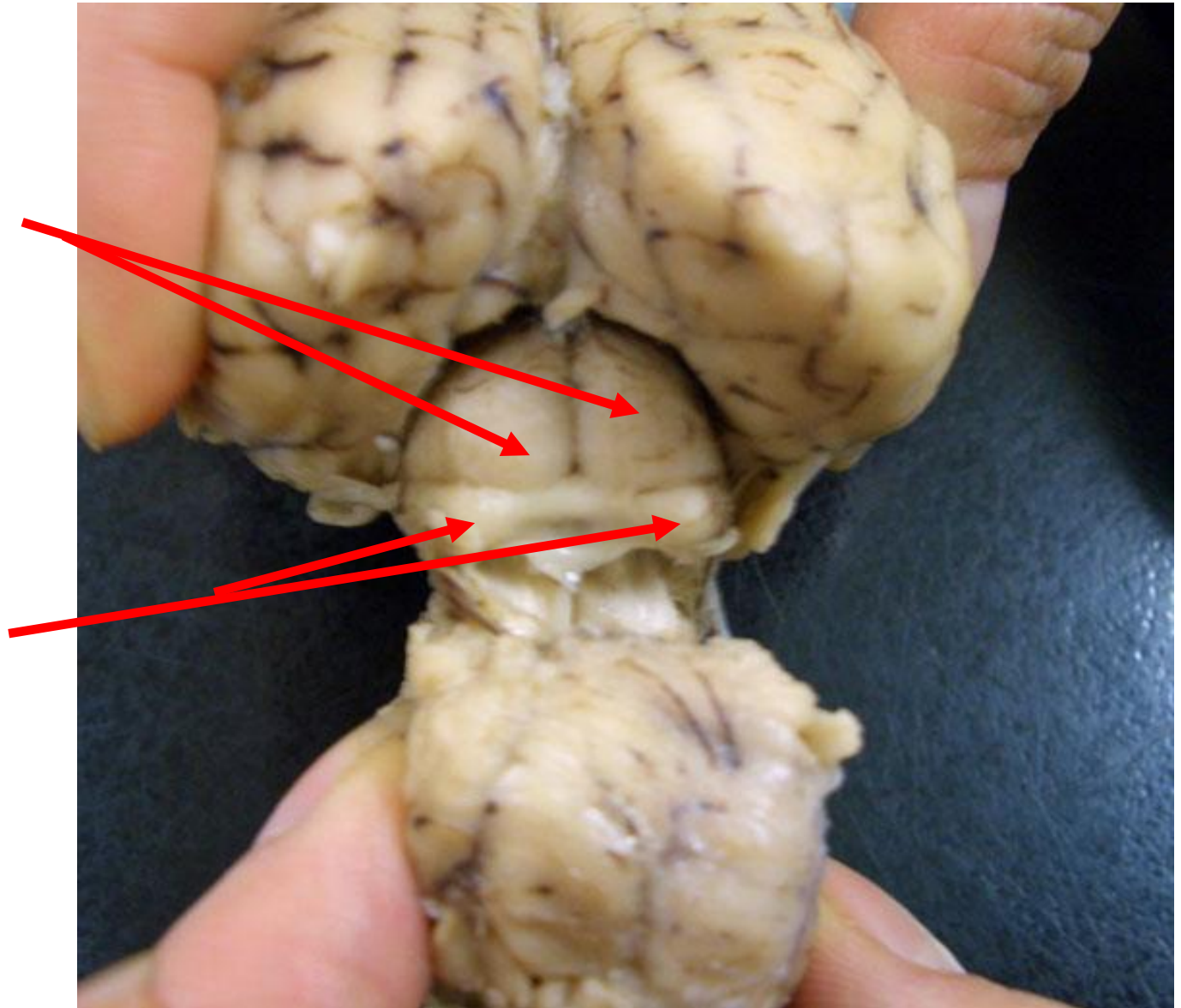

Sagittal Section

Cerebellum

Cerebrum

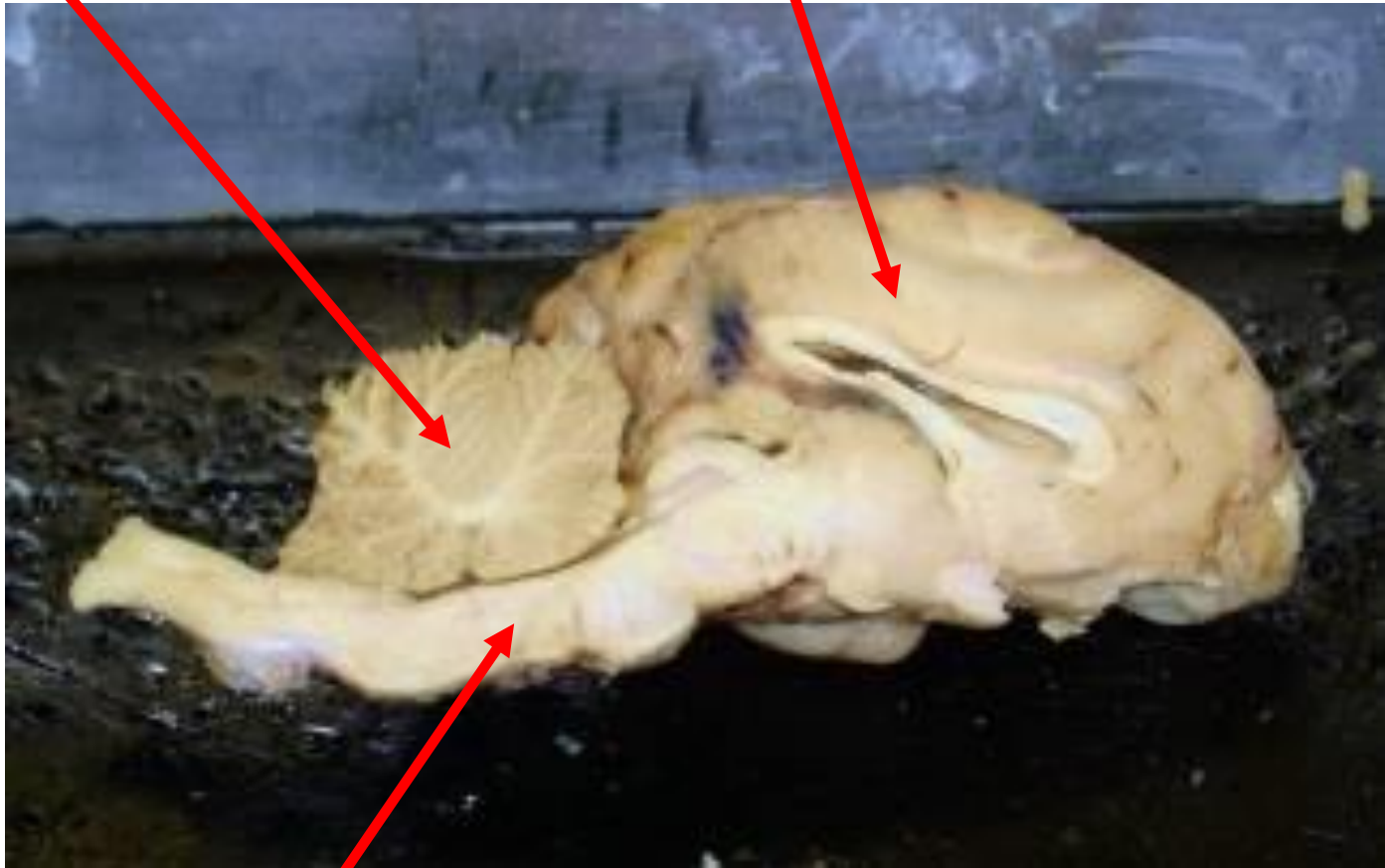

Brain Stem

Sagittal Section



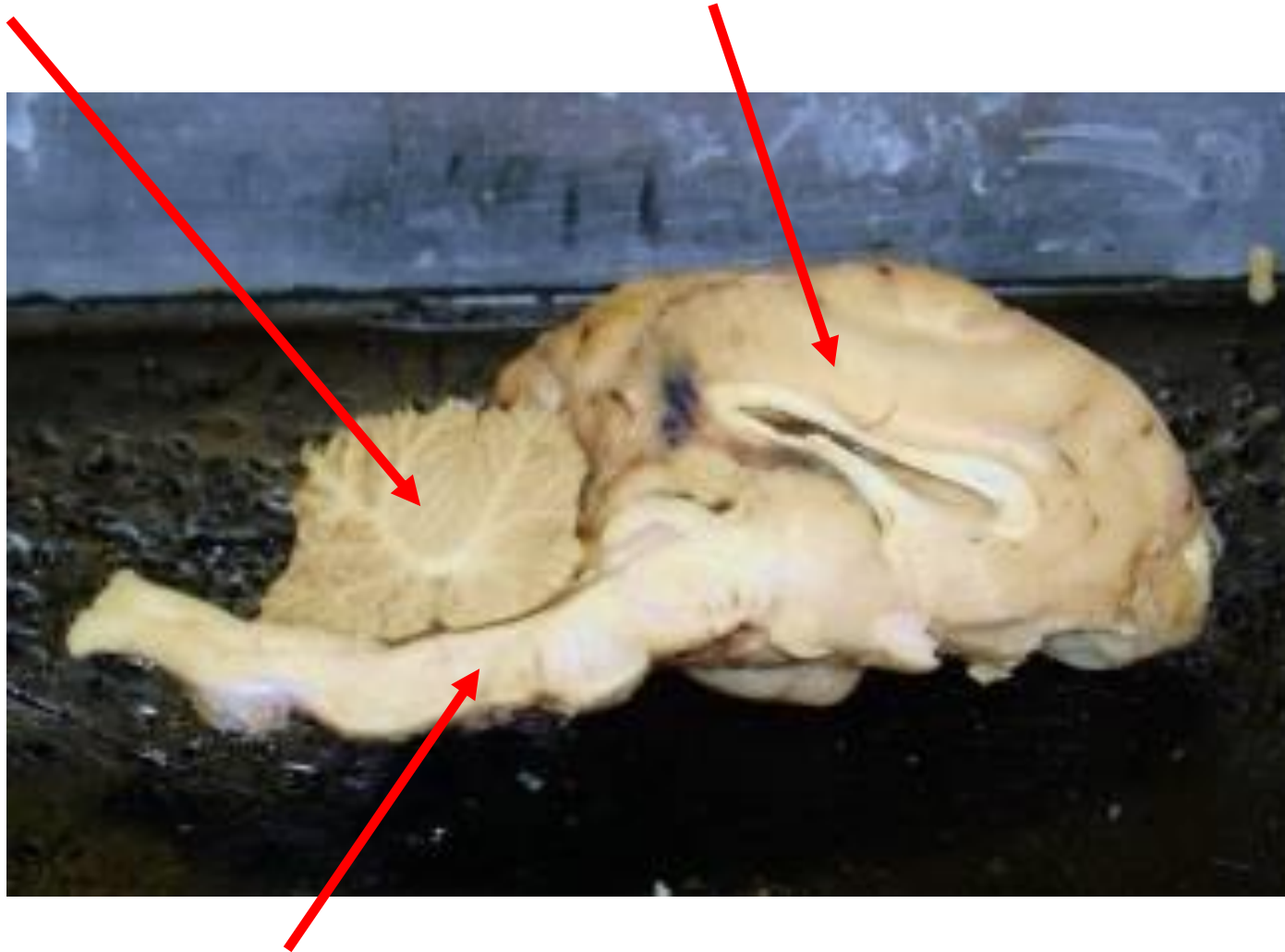

Sagittal Section

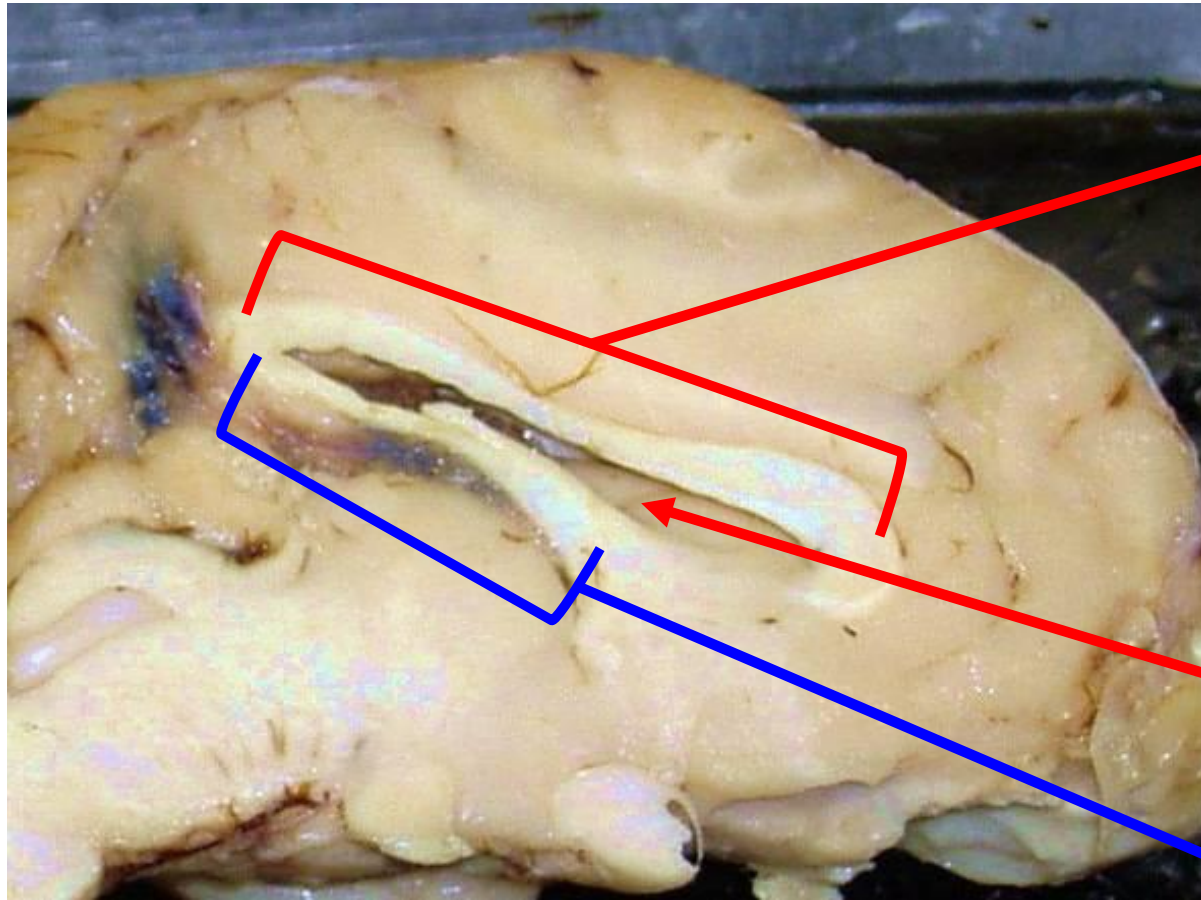

Corpus Callosum

Lateral Ventricle

Fornix

Sagittal Section

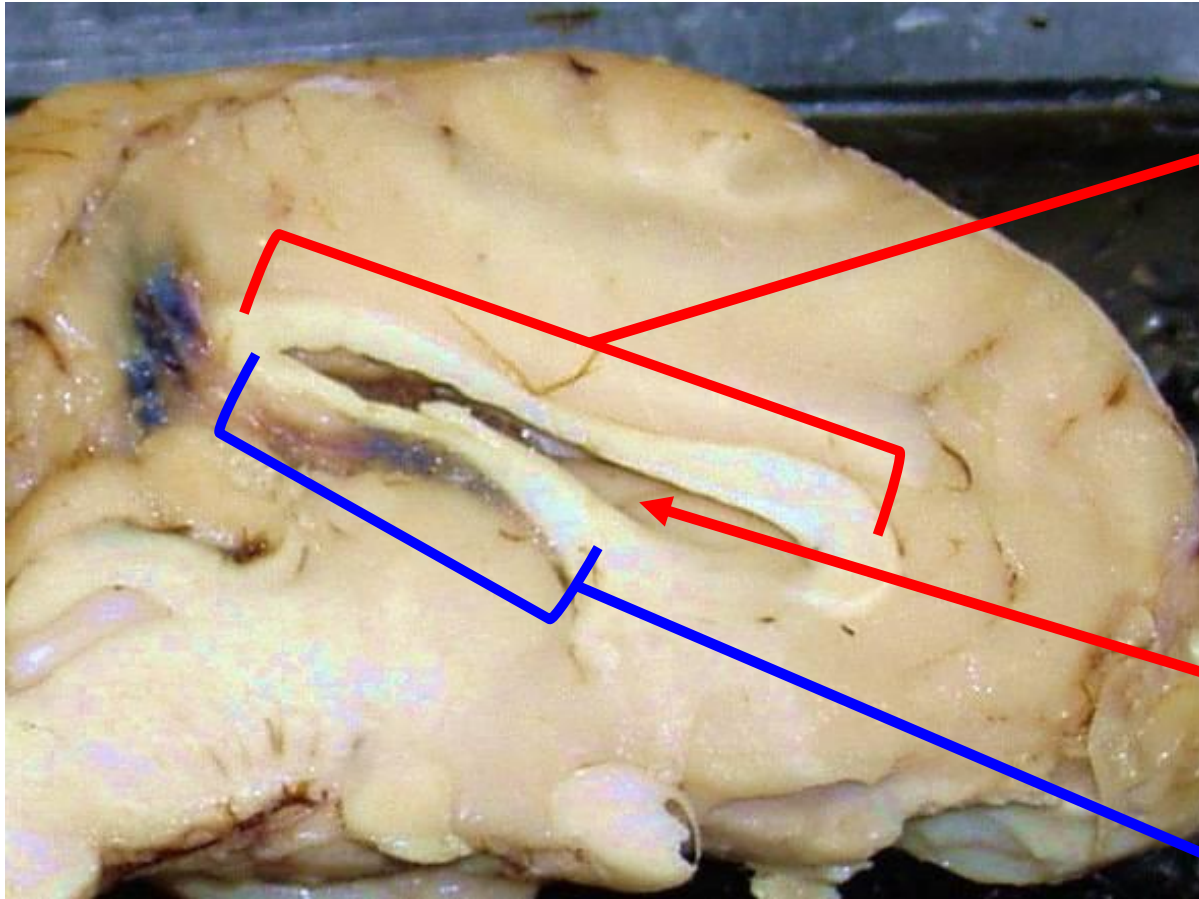

Sagittal Section

**Pineal Gland
(body)**



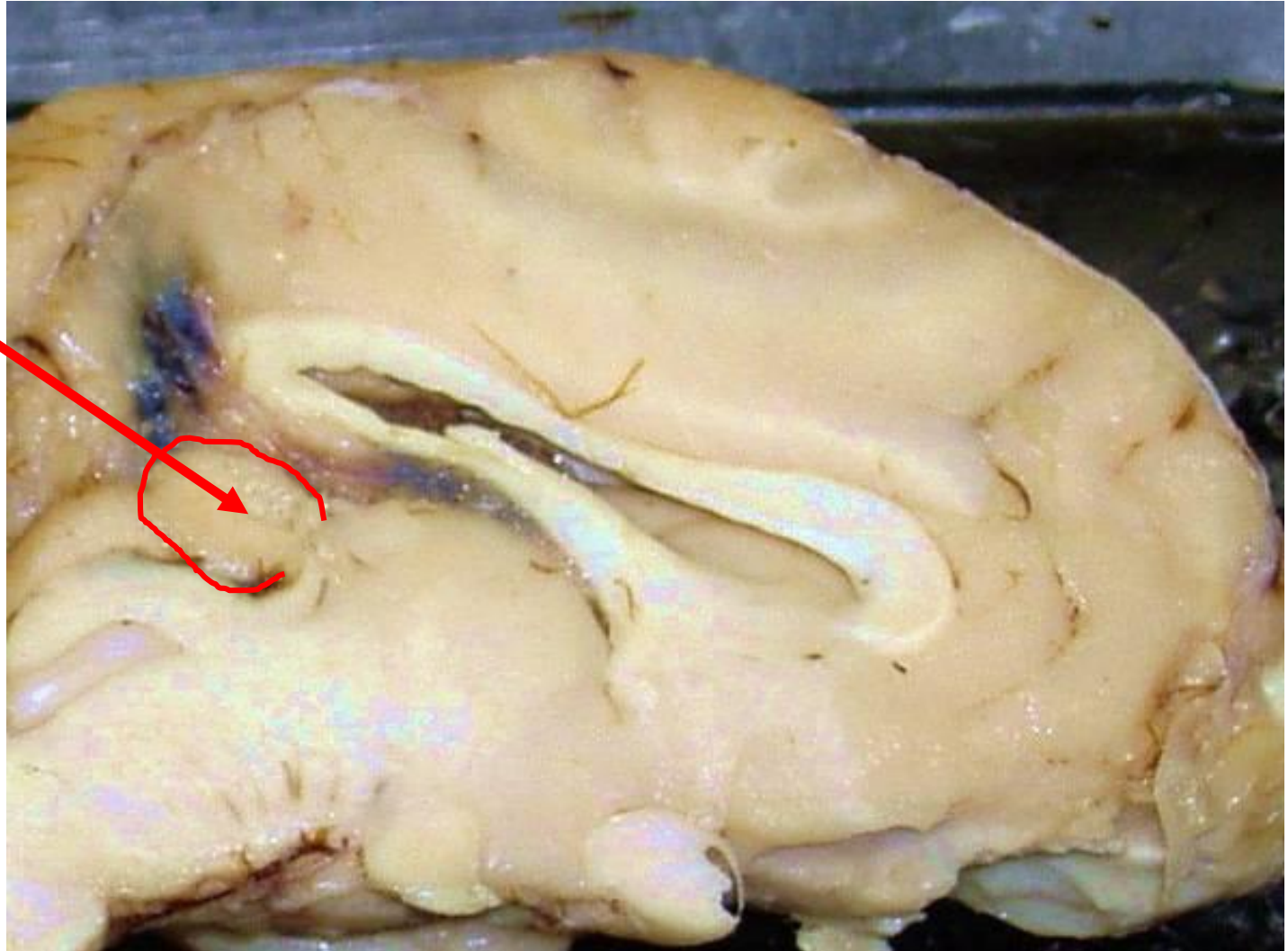

Sagittal Section



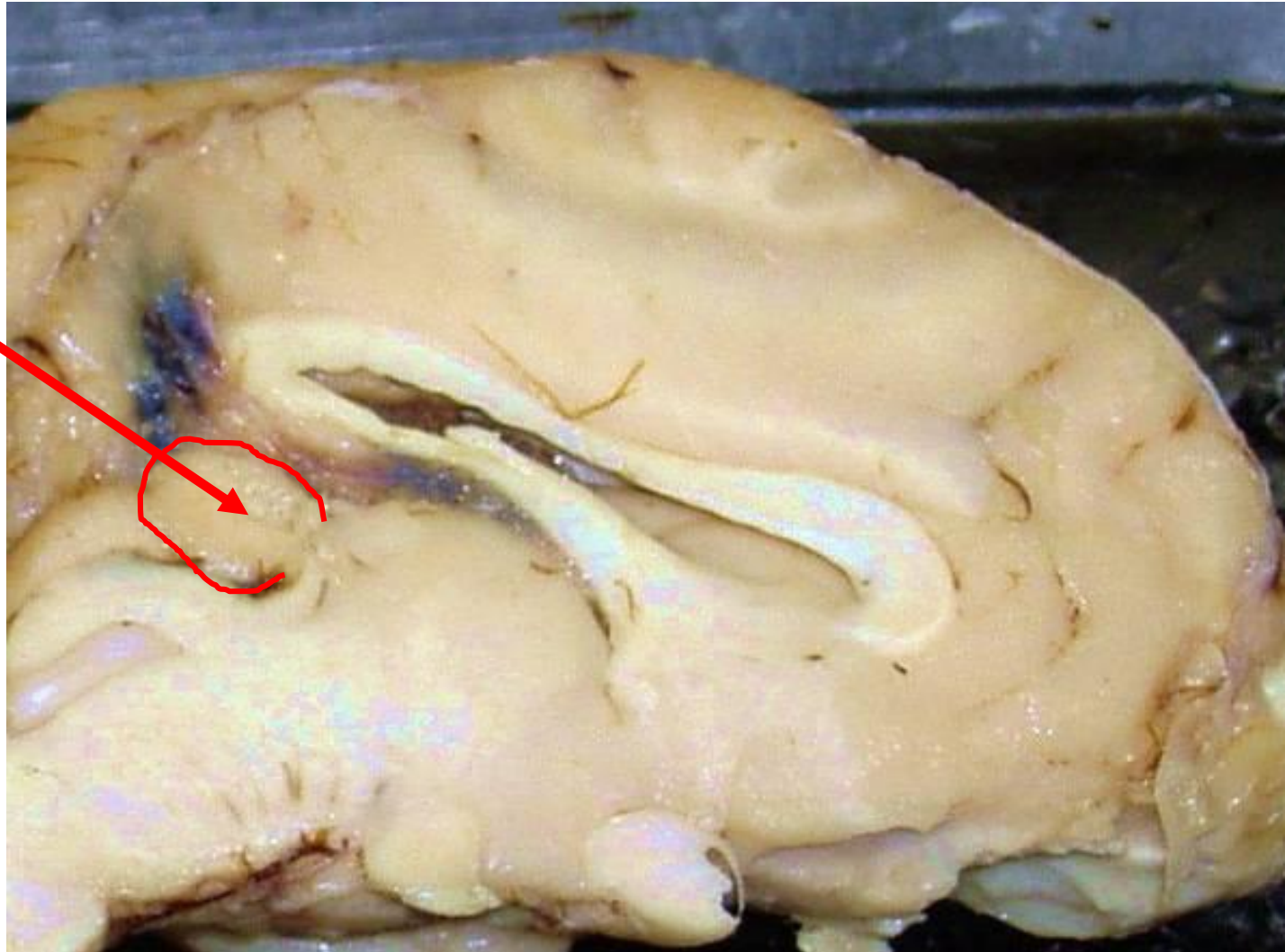

Sagittal Section

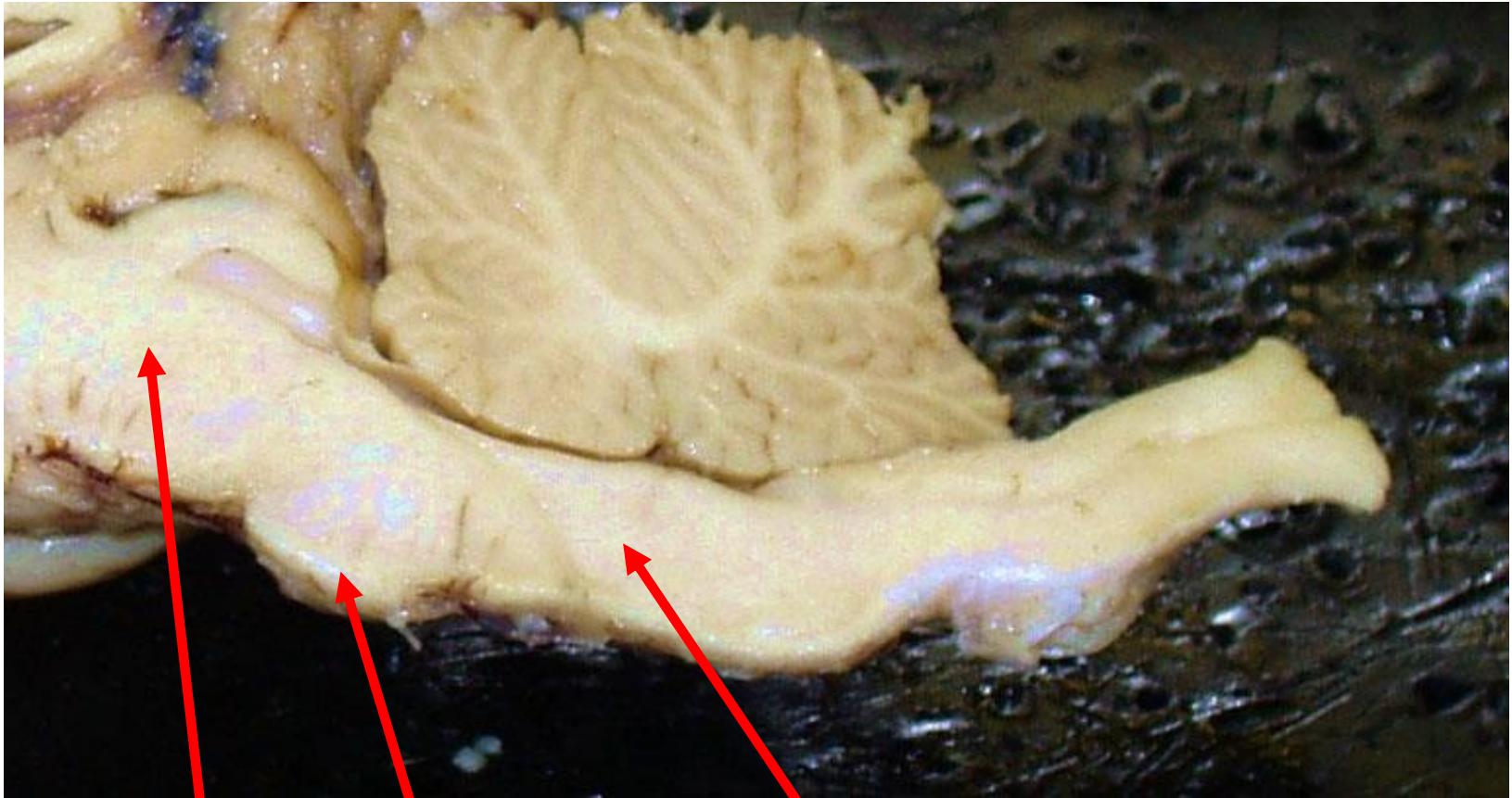

Midbrain

Pons

Medulla Oblongata

Sagittal Section



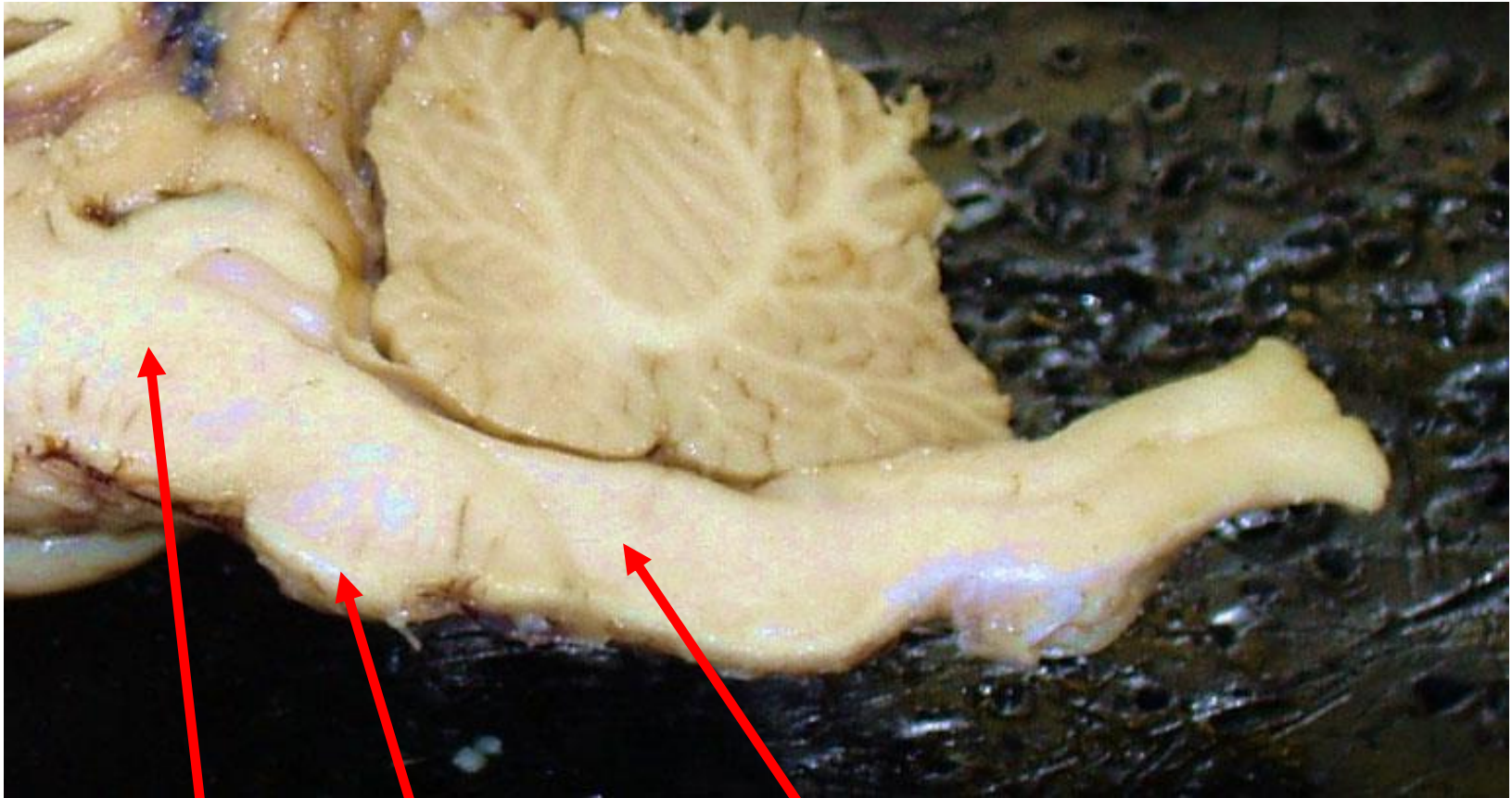

Midbrain

Pons

Medulla Oblongata

Sagittal Section

